

SID



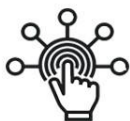

سرویس های ویژه



سرویس ترجمه تخصصی



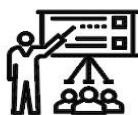

کارگاه های آموزشی



بلاگ مرکز اطلاعات علمی



عضویت در خبرنامه



فیلم های آموزشی

کارگاه های آموزشی مرکز اطلاعات علمی جهاد دانشگاهی



آموزش آنلاین ابزار پژوهش کمی (کاربره نرم افزار SPSS)

کارگاه آنلاین کاربرد نرم افزار SPSS در پژوهش



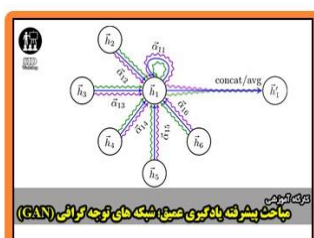

مباحث پیشرفته یادگیری عمیق شبکه های توجه گرافی (GAN)

مباحث پیشرفته یادگیری عمیق؛ شبکه های توجه گرافی (Graph Attention Networks)



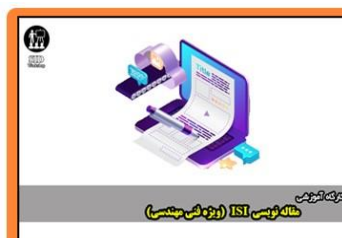

مقاله نویسی ISI (روزه علمی مهندسی)

کارگاه آنلاین مقاله نویسی IEEE و ISI ویژه فنی و مهندسی

Central Venous Cannulation of the Internal Jugular Vein Using Ultrasound-Guided and Anatomical Landmark Techniques

Mehdi Fathi,¹ Azra Izanloo,² Saeed Jahanbakhsh,^{3,*} Mehryar Taghavi Gilani,¹ Ali Majidzadeh,¹ Azam Sabri Benhangi,³ and Naser Paravi⁴

¹Cardiac Anesthesia Research Center, Faculty of Medicine, Mashhad University of Medical Sciences, Mashhad, Iran

²Research and Education Department, Razavi Hospital, Mashhad, Iran

³Faculty of Medicine, Mashhad University of Medical Sciences, Mashhad, Iran

⁴Cardiac Anesthetist, Mashhad University of Medical Sciences, Mashhad, Iran

*Corresponding author: Saeed Jahanbakhsh, Faculty of Medicine, Mashhad University of Medical Sciences, Mashhad, Iran. Fax: +98-5138525209, E-mail: mandala_110@yahoo.com

Received 2015 December 26; Revised 2016 February 14; Accepted 2016 February 20.

Abstract

Background: Central venous cannulation is a current and important procedure used in the operating room and intensive care unit. Some studies have shown that the application of ultrasound-guided cannulation can improve the success rate of surgery, save time, reduce the number of required needlesticks, and mitigate many complications compared to anatomical landmark-guided cannulation.

Objectives: The aim of the present study was to draw a comparison between central venous cannulation of the internal jugular vein using ultrasound-guided and anatomical landmark-guided techniques.

Patients and Methods: A total of 321 patients scheduled for cardiac surgery in the surgical ward of a general hospital were randomly treated with central venous cannulation using either anatomical landmarks (150 patients) or ultrasound guidance (170 patients). The demographic data of patients, the success rate of cannulation, the execution time, and the number of attempts for successful cannulation as well as the complications were recorded and subjected to statistical analysis.

Results: The success rate of cannulation was 98.7% in the anatomical landmark-guided group and 99.4% in the ultrasound-guided group. The average operation times were 46.05 and 45.46 seconds in the anatomical landmark and ultrasound-guided groups, respectively. The two groups were not significantly different in terms of the success rates of treatment, the number of attempts, the time required for successful cannulation, or the prevalence of complications ($P > 0.05$) other than carotid artery puncture ($P = 0.04$)

Conclusions: In our conditions, the use of an anatomical landmark-guided procedure was the preferred treatment method due to limited resources and a lack of adequate training.

Keywords: Internal Jugular Vein, Ultrasound, Anatomic Landmark

1. Background

The placement of a central venous catheter either through the internal jugular or subclavian vein is essential in cardiac surgery (1). The catheter usually has multiple paths through which fluids, blood, or inotropic medication is administered. In addition, the monitoring of central venous pressure as well as pulmonary artery pressure is implemented through central veins (2). One of the critical aspects of cardiovascular assessment is the indirect measurement of central venous pressure (CVP) through the physical examination of blood vessels of the neck, but it is not free from complications. The jugular vein is difficult to palpate in more than 20% of patients, so the measurements of normal, low, or high levels of CVP are inaccurate, especially in critically ill patients. These problems also appear in patients scheduled for surgery; sometimes,

even drastic changes of CVP go undetected. As a result, the direct measurement of CVP is frequently required in patients with hemodynamic instability, as well as those undergoing major surgery (3).

On the other hand, the use of central venous cannulation can be associated with side effects, which are both dangerous for patients and can raise costs. Mechanical complications associated with central venous cannulation have been reported in 5% - 9% of patients, infectious complications in 5% - 26%, and thrombotic complications in 2% - 26% of patients. These side effects are associated with several factors, including the anatomy and conditions of patients or the operator's experience (4). For these reasons, several studies have demonstrated that the use of ultrasound in central venous cannulation can mitigate complications and also reduce the vein access time and related costs (5). In addition, studies have also used ultrasound for

pain management following abdominal surgery (6).

2. Objectives

Given the technical difficulties and the risk of serious complications, such as carotid and subclavian artery puncture, pneumothorax, hemothorax, and hematoma in cardiac patients undergoing anticoagulant therapy, this study explored the use of ultrasound technology for the convenient and accurate insertion and reduced complications compared to anatomical landmark-based procedures.

3. Patients and Methods

Initially, 321 patients were randomly assigned to either the control (anatomical landmark-guided) or experimental (ultrasound-guided) groups based upon the order of their entrance to the operating room. Patients who had a right jugular vein cannulation for any reason, such as those who required hemodialysis, were excluded from this study. After obtaining the written informed consent of patients and following the administration of anesthesia and complete monitoring of standards, the procedure was carried out by an anesthesiologist with at least 10 years of relevant work in the field in the landmark-based procedure group and by a sonography specialist who had at least 5 years of relevant experience in the field for the experimental group (ultrasound-guided). Cannulation was implemented using a 7-FR catheter through the right internal jugular vein using the Seldinger approach. The time was calculated by the relevant head nurse using a stopwatch from the moment the needle was inserted until the time of blood aspiration. The number of attempts was recorded in both groups. Moreover, the number of arterial punctures was also recorded, and patients were examined for any sign of swelling or hematoma around the target area or pneumothorax up to 24 hours after the treatment. The preliminary data were recorded in a check list. The data were then input into the Statistical Package for the Social Sciences (SPSS) software, and a descriptive statistical analysis was conducted.

3.1. Cannulation Procedure Using Anatomical Landmarks

Patients were placed in the supine position, and their heads were rotated about 30 degrees to the left. The operator wore sterile gloves, a gown, a cap, and a mask. The skin was disinfected with iodine solution, and sterile drapes were placed on the area. The right internal jugular vein was punctured using a 3.4-inch and 18-gauge needle attached to a 5-cc syringe. Insertion was carried out with the Seldinger approach.

3.2. Ultrasound-Guided Cannulation Technique

The two-dimensional ultrasound linear probe was covered by a 7.5-MHz transducer (Sonosite, USA) using a sterile sheet. The carotid artery and the internal jugular vein were identified by the anatomical features at the site, vein compressibility, vein respiration changes, and pulsation of the carotid artery. All ultrasounds were performed by a single operator. The skin was swabbed with a sterile saline solution, and the probe was placed on the thyroid cartilage under sterile conditions to detect the right internal jugular vein. The location and angle of the needle catheterization was determined by the ultrasound image.

4. Results

In this study, 321 adult patients undergoing cardiac surgery who had been admitted to a general hospital were studied during a 4-month period from the beginning of November until the end of February 2013; 151 of these patients, including 49 females and 102 males, received central venous cannulation using an anatomical landmark-guided technique, while the remaining 170 patients (67 females and 103 males) underwent ultrasound-guided internal venous cannulation. The Chi square test did not show a significant difference between the two groups in terms of gender ($P = 0.195$).

Similarly, the results of an independent t-test did not reveal a significant age difference between the patients in the control group (mean age: 62.15 ± 9.76 years) and the patients in the experimental group (mean age: 64.45 ± 11.29) ($P = 0.052$). Further, an independent t-test did not demonstrate a significant difference between the two groups in terms of the number of required needlesticks ($P = 0.836$). As shown in [Figure 1](#), in the anatomical landmark group, catheterization was successful in 92.7% of patients on the first attempt, 4% on the second attempt, and 3.3% in subsequent attempts.

Also, in the ultrasound group, catheterization was successful on the first try in 91.8% of patients, on the second attempt in 4.6%, and on subsequent attempts in 3.6%. The mean number of needlesticks required for the success of the operation was 1.14 in the anatomical landmark group (SD: 0.51) and 1.12 in the ultrasound group (SD: 0.52).

As shown in [Table 1](#), the two groups were compared from different aspects, but no significant difference was observed between the two groups except for the artery puncture ($P = 0.04$).

According to the results, the failure rates of ultrasound-guided cannulation and anatomical landmark-guided cannulation were 0.6% and 1.3, respectively, which were not significantly different ($P = 0.494$).

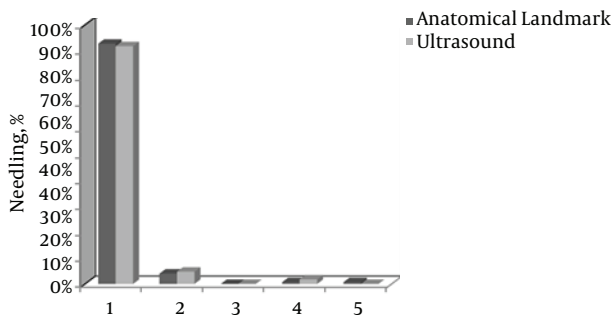

Figure 1. The Relative Frequency of the Number of Needlesticks Required for Patients in Both Groups

Table 1. A Comparison of the Two Groups From Different Aspects

Variable	Positive, %	P Value
Uncomplicated cannulation		0.670
Anatomical landmark cannulation	6.5	
Ultrasound-guided cannulation	7.8	
Artery puncture		0.04
Anatomical landmark cannulation	9.9	
Ultrasound-guided cannulation	4.1	
Emphysema		0.883
Anatomical landmark cannulation	2.0	
Ultrasound-guided cannulation	1.8	
Pneumothorax		0.345
Anatomical landmark cannulation	0.0	
Ultrasound-guided cannulation	0.6	
Hematoma		0.883
Anatomical landmark cannulation	2.0	
Ultrasound-guided cannulation	1.8	

Further, the reported time required for cannulation was 46.05 ± 12.7 and 45.46 ± 10.9 seconds for the ultrasound-guided and anatomical landmark-guided cannulations, respectively, without any significant difference between the two groups ($P = 0.494$).

5. Discussion

The results of this study indicated that the two groups were not significantly different in terms of the success rate of catheterization. Our findings were consistent with those of Turker (7) and Ray (2). While Denys et al. reported a success rate of 100% and 88.1% for their ultrasound-guided cannulation group and control group, respectively,

in which the two groups were significantly different (8), as shown in other studies (1, 4, 9-11), it seems that this difference may have been due to the fact that limited access to equipment and machinery in Iran has encouraged physicians to use other techniques, such as anatomical landmarks, which explain the insignificant difference between the two techniques.

In this paper, the mean number of needlestick attempts was relatively consistent with the study of Karakitsos (4), although the difference was not statistically significant here but was in Karakitsos's investigation, which could be due to differences in sample size.

The execution time of the reported procedure in this paper was less than that reported in Turker's study (7). As for cannulations without complications, Rando's (12) findings were consistent with this study, in which there were fewer complications in the ultrasound group compared to the anatomical landmark-guided group, though the difference was not significant.

This study showed that the artery puncture made using the anatomical landmark-guided technique was greater than the ultrasound-guided procedure during catheterization, which is in line with the results of Rirapetian (1).

In this study, factors such as obesity, tracheostomy, and thrombosis were exclusion criteria because they made the anatomic landmarks difficult to locate.

5.1. Conclusion

According to the results of this study, under current conditions and due to limited resources and a lack of adequate training, the use of anatomical landmarks will continue to be the preferred method of treatment in Iran.

Acknowledgments

The authors would like to express their gratitude to the research deputy of Mashhad University of Medical Sciences for the support of this project. This paper was extracted from the thesis of the fifth author in this research (No: 921749).

Footnotes

Authors' Contribution: Mehdi Fathi, Saeid Jahanbakhsh, design of the project, doing and supervision of the study; Azra Izanloo, Mehdi Fathi, writing the manuscript and interpretation of data, analysis of data; Ali Majidzadeh, Mehryar Taghavi and Mehdi Fathi, Saeid Jahanbakhsh, Azam Ssabri Benhangi, Naser Paravi, design of the project, doing the study and acquisition of data.

Funding/Support: This study was supported by the research deputy of Mashhad at the University of Medical Sciences

References

- Airapetian N, Maizel J, Langelle F, Modeliar SS, Karakitsos D, Dupont H, et al. Ultrasound-guided central venous cannulation is superior to quick-look ultrasound and landmark methods among inexperienced operators: a prospective randomized study. *Intensive care med*. 2013;**39**(11):1938–44.
- Ray BR, Mohan VK, Kashyap L, Shende D, Darlong VM, Pandey RK. Internal jugular vein cannulation: A comparison of three techniques. *J Anaesthesiol Clin Pharmacol*. 2013;**29**(3):367–71. doi: [10.4103/0970-9185.117115](https://doi.org/10.4103/0970-9185.117115). [PubMed: [24106363](https://pubmed.ncbi.nlm.nih.gov/24106363/)].
- Miller RD, Eriksson LI, Fleisher LA, Wiener-Kronish JP, Young WL. Anesthesia. *Elsevier Health Sciences*. 2009.
- Karakitsos D, Labropoulos N, De Groot E, Patrianakos AP, Kouraklis G, Poularas J, et al. Real-time ultrasound-guided catheterisation of the internal jugular vein: a prospective comparison with the landmark technique in critical care patients. *Crit Care*. 2006;**10**(6):R162. doi: [10.1186/cc5101](https://doi.org/10.1186/cc5101). [PubMed: [17112371](https://pubmed.ncbi.nlm.nih.gov/17112371/)].
- Al-Dabbagh A, Al-Dabbagh AAT, Altaie AH. Ultrasound-guided cannulation of internal jugular vein in comparison with the landmark technique for successful rate, easiness & immediate complications in intensive care unit.
- Gharaei H, Imani F, Almasi F, Solimani M. The Effect of Ultrasound-guided TAPP on Pain Management after Total Abdominal Hysterectomy. *Korean J Pain*. 2013;**26**(4):374–8. doi: [10.3344/kjp.2013.26.4.374](https://doi.org/10.3344/kjp.2013.26.4.374). [PubMed: [24156004](https://pubmed.ncbi.nlm.nih.gov/24156004/)].
- Turker G, Kaya FN, Gurbet A, Aksu H, Erdogan C, Atlas A. Internal jugular vein cannulation: an ultrasound-guided technique versus a landmark-guided technique. *Clinics (Sao Paulo)*. 2009;**64**(10):989–92. doi: [10.1590/S1807-59322009001000009](https://doi.org/10.1590/S1807-59322009001000009). [PubMed: [19841706](https://pubmed.ncbi.nlm.nih.gov/19841706/)].
- Denys BG, Uretsky BF, Reddy PS. Ultrasound-assisted cannulation of the internal jugular vein. A prospective comparison to the external landmark-guided technique. *Circulation*. 1993;**87**(5):1557–62. [PubMed: [8491011](https://pubmed.ncbi.nlm.nih.gov/8491011/)].
- Chuan WX, Wei W, Yu L. A randomized-controlled study of ultrasound prelocation vs anatomical landmark-guided cannulation of the internal jugular vein in infants and children. *Paediatr Anaesth*. 2005;**15**(9):733–8. doi: [10.1111/j.1460-9592.2004.01547.x](https://doi.org/10.1111/j.1460-9592.2004.01547.x). [PubMed: [16101703](https://pubmed.ncbi.nlm.nih.gov/16101703/)].
- Koroglu M, Demir M, Koroglu BK, Sezer MT, Akhan O, Yildiz H, et al. Percutaneous Placement of Central Venous Catheters: Comparing the Anatomical Landmark Method with the Radiologically Guided Technique for Central Venous Catheterization Through the Internal Jugular Vein in Emergent Hemodialysis Patients. *Acta Radiologica*. 2006;**47**(1):43–7. doi: [10.1080/02841850500406845](https://doi.org/10.1080/02841850500406845).
- Lamperti M, Cortellazzi P, D'Onofrio G, Subert M, Falcone C, Filipini G, et al. An outcome study on complications using routine ultrasound assistance for internal jugular vein cannulation. *Acta Anaesthesiologica Scandinavica*. 2007;**51**(10):1327–30. doi: [10.1111/j.1399-6576.2007.01442.x](https://doi.org/10.1111/j.1399-6576.2007.01442.x).
- Rando K, Castelli J, Pratt JP, Scavino M, Rey G, Rocca ME, et al. Ultrasound-guided internal jugular vein catheterization: a randomized controlled trial. *Heart Lung Vessel*. 2014;**6**(1):13–23. [PubMed: [24800194](https://pubmed.ncbi.nlm.nih.gov/24800194/)].

SID



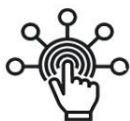

سرویس های ویژه



سرویس ترجمه تخصصی



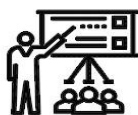

کارگاه های آموزشی



بلاگ مرکز اطلاعات علمی



عضویت در خبرنامه

فیلم های آموزشی

کارگاه های آموزشی مرکز اطلاعات علمی جهاد دانشگاهی



کارگاه آنلاین کاربرد نرم افزار SPSS در پژوهش



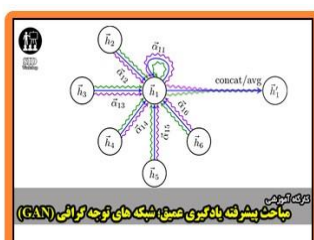

مباحث پیشرفته یادگیری عمیق؛ شبکه های توجه گرافی (Graph Attention Networks)



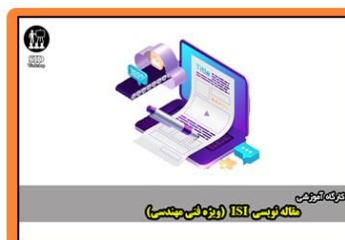

کارگاه آنلاین مقاله نویسی ISI و IEEE ویژه فنی و مهندسی